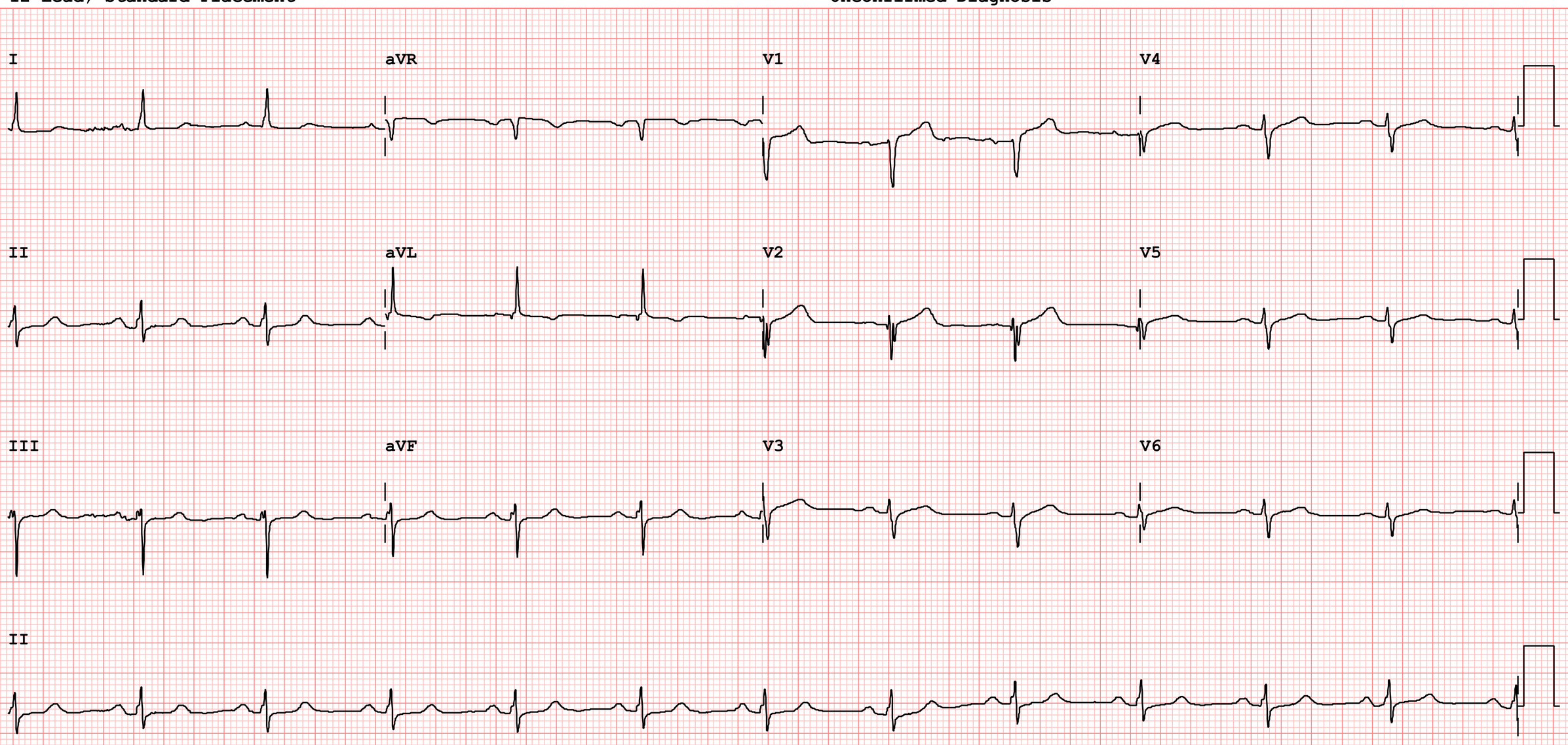
PITTALA BONDHAIAH 17/04/2021 16:37:40

68 Years Male SRINIVASA HEART CENTRE,HNK,WGL.

Rate	73	. SINUS RHYTHM.....normal P axis, V-rate 50- 99
RR	822	. LOW VOLTAGE, PRECORDIAL LEADS.....precordial leads <1.0mV
PR	169	. ABNORMAL R-WAVE PROGRESSION, LATE TRANSITION.....QRS area<0 in V5/V6
QRSD	93	. BASELINE WANDER IN LEAD(S) V1
QT	371	
QTcB	409	
QTcF	396	
--AXIS--		
P	62	
QRS	-9	- OTHERWISE NORMAL ECG -
T	78	

12 Lead; Standard Placement Unconfirmed Diagnosis



Device: Speed: 25 mm/sec Limb: 10 mm/mV Chest: 10.0 mm/mV F 60~ 0.15-150 Hz 100B CL P?